









These are the Signs of

IBH
& / or
HPS

caused by Chicken Adenovirus

Dr B C Dutta

5

6

Inclusion Body Hepatitis (IBH)

is a viral disease characterized by haemorrhages & necrotic changes in liver and kidneys, accompanied by intra-nuclear inclusion bodies.

Hydro-Pericardium Syndrome (HPS)

is another viral disease of characterized by Accumulation of Fluid in Peritoneal Cavity (Sac covering Heart)

Dr B C

HPS is very Common with IBH

HPS & IBH are 2 diff disease caused by similar type Adenovirus

HPS & IBH are commonly mistaken as a single disease

0

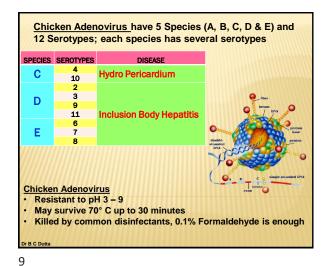

Chicken Adenovirus

- Once infected, the birds remain carrier for life, shed virus in poultry environment till death
- · Vertical Transmission is very important
- Horizontal Transmission is most common; all excreta like feces & nasal dropping are carrier but feces is main
- · Air Transmission is very rare
- Transmission is mainly through People & Fomites (via Vehicle, Equipment, Eggs)
- Recovered birds are resistant to reinfection for 45 days

10

Clinical Signs

- Sudden start of mortality
- Peak Mortality in 3 4 days and may remain 2 – 3 weeks
- Disease may come even on 7th day
- Sick birds lie in crouching position
- Ruffled feathers
- Death in 48 hours
- Mortality may be 10 30%
- Sometime there is no clinical signs but PM reveals damage kidneys & necrotic liver

Dr B C Du

Clinical Lesions

A characteristic lesion is enlarged, dystrophic liver with yellowish colour and crumbly texture

Haemorrhagic Kidneys with Urate deposits

Immune system Bursa, Spleen & Thymus are affected like in Gumboro Disease (IBD)

Bursa may be enlarged or small with haemorrhagic lesions inside. Gelatinous secretions are common

Spleen & Thymus usually enlarged & congested

Dr B C Du

11 12

13/04/2020

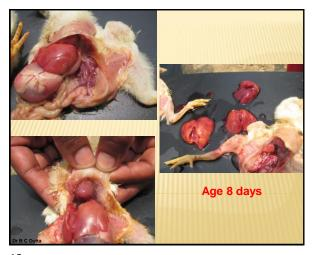

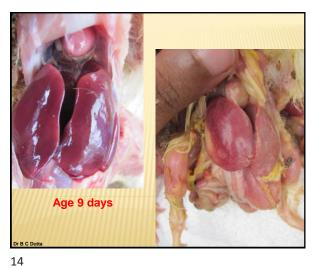

13

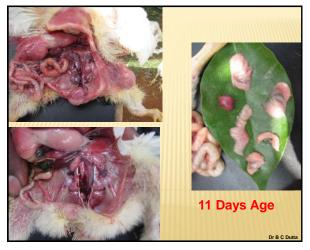

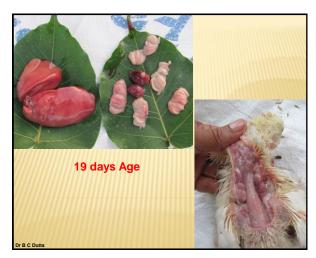

15 16

13/04/2020

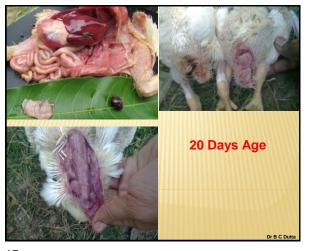

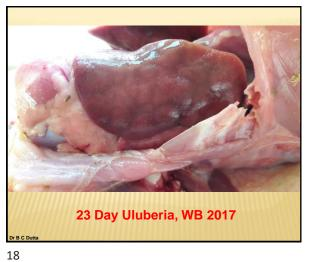

17

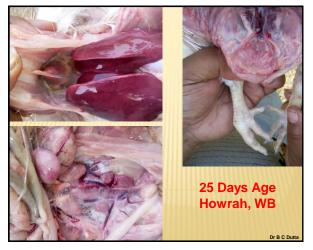

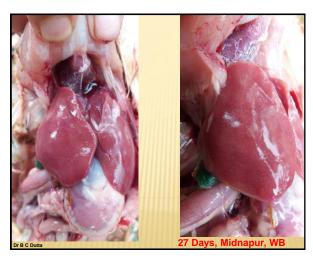

19 20

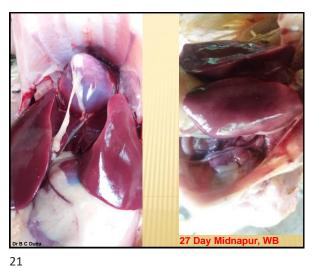

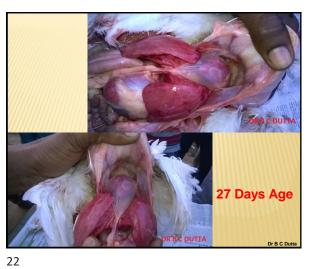

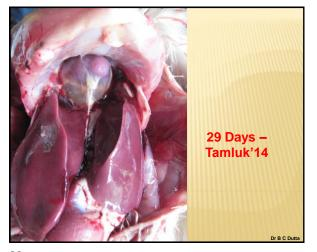

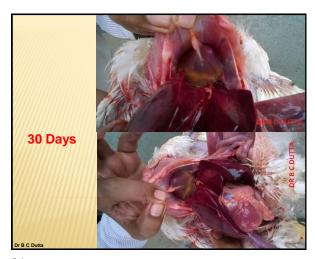

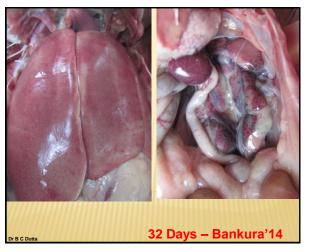



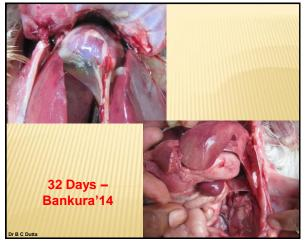

There is No Treatment of IBH No Successful Vaccine so far Biosecurity is the Answer Avoiding Stress to Newly Hatched Chicks from Mycotoxin, Immunosuppressive diseases and Faulty Brooding HELPS REDUCING LOSSES from IBH

27 28



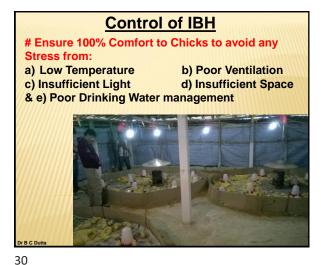

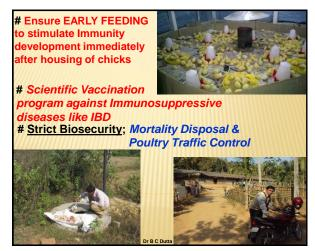

on Contract Broiler Farming Integration IBH / HPS causing huge damage to Broiler farming Integration and the Industry suffering round the year due to # Lack of Awareness about the disease # No Biosecurity at farm # Spread of Disease through Line Supervisors of Integration (Horizontal Spread through Poultry Traffic) Daily # Ready Bird Vehicle spreading the IBH constantly after they carry recovered birds one time and # Inability to produce effective Vaccine by the poultry scientific community

IBH Effects

31 32

Direct / Visible LOSS

In Broiler IBH directly causes

- High Mortality
- Low Body Weight
- High FCR

IBH also damage the immune system resulting Immuno-suppression & Vaccine Failure, indirectly inviting several other infections present in the poultry locality:

- E coli
- CRD
- Coccidiosis & Necrotic Enteritis
- IBD or Gumboro
- RD or ND
- LPAI

33

Example

- In most part of India a Integration farmer with 1,000 Chicks normally Sales 2,000 Kg Ready Broiler after 36 – 37 days with 4 – 5% mortality & Body Wt 2.100 Kg
- In case of IBH the same farmer Sales 1400 1500 Kg Ready Broiler with 15 – 20% Mortality and Body Wt 1.700 – 1.800 Kg
- The Loss to the Farmer is 500 Kg Ready Broiler, Value of which is Rs 37,000/
- In Integration system, due to High FCR & High Mortality the farmer will get a GC of hardly Rs 6,000 – 7,000/ instead of normal Rs 15,000 – 17,000/

That's the Suffering

34

,

Effect on Broiler Farming Integration

In-Visible LOSS

IBH problem increasing every year creating fear psychosis in poultry community

Increasing Mortality every year created Panic among Small & Medium Broiler Integrators.

They are absolutely clueless

<u>Viability of this type of Integration is</u> under threat.

Dr B C Dutt



35 36